



Figure 2 Dystrophic finger nail with wedge-shaped deformity



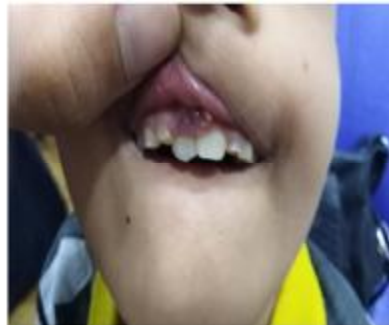

Figure 3 Natal teeth



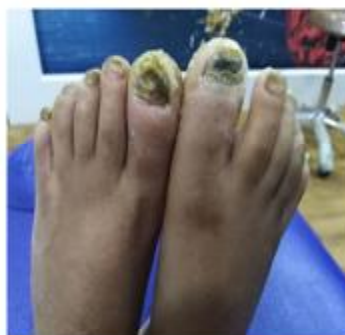

Figure 1
Dystrophic toe nails with subungual hyperkeratosis

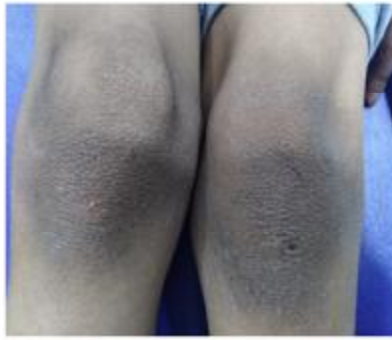

Figure 4
Follicular hyperkeratosis of knees

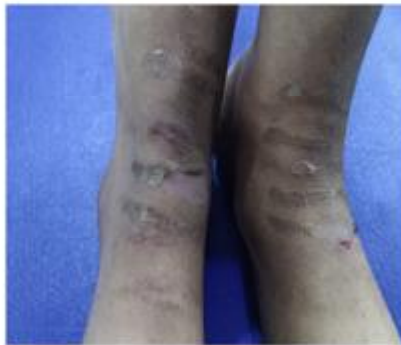

Figure 5
hyperkeratotic plaque



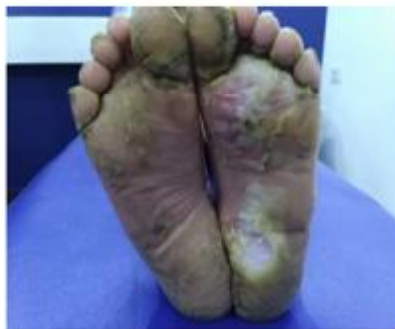

Figure 6
plantar keratoderma

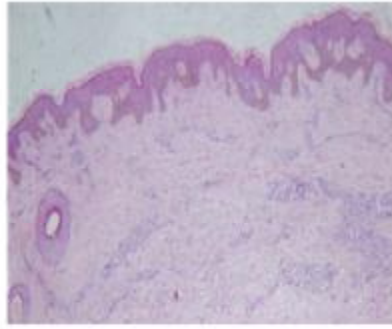

Figure 7
showing orthokeratosis and
acanthosis (H and E, $\times 10$)