**Figure 1** 12 lead ECG) showing normal sinus, normal left axis, 1-2 mm ST-elevation in precordial leads V1-V3.



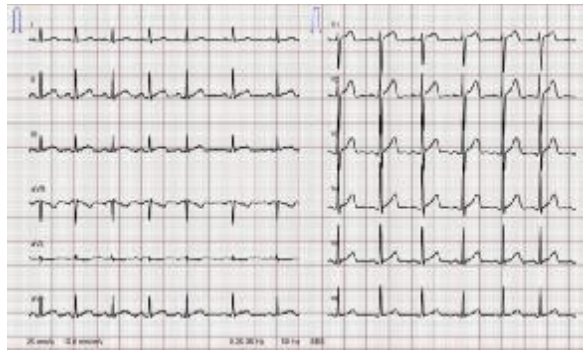

**Figure 2** Coronary angiography RAO 15/CR 30 views showing hazy thrombus like mass in proximal LAD.



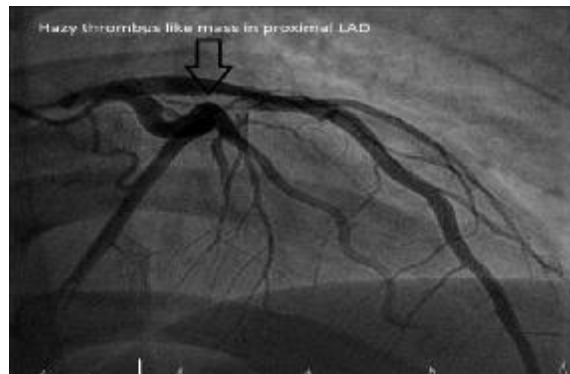

**Figure 3** OCT image using C7 DRAGONFLY™ ( St. Jude Medical) confirming the presence of thrombus in proximal LAD.



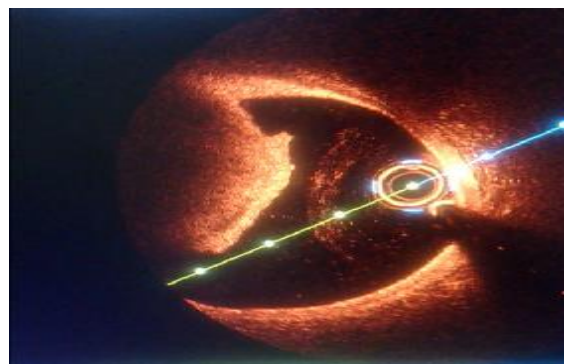

**Figure 4** OCT image using C7 DRAGONFLY™ ( St. Jude Medical) showing mild stent apposition in proximal LAD.



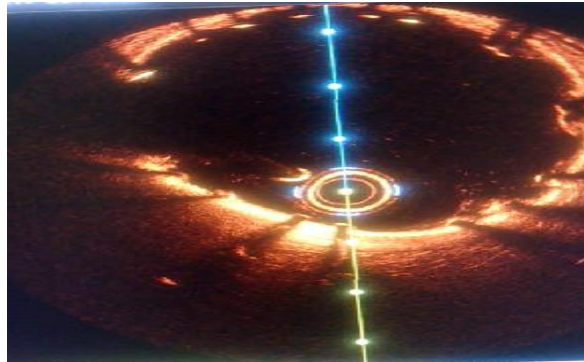

**Figure 5** Coronary angiography RAO 25/Caudal 33 view showing excellent final angiographic results after stenting with 1 DES.

