

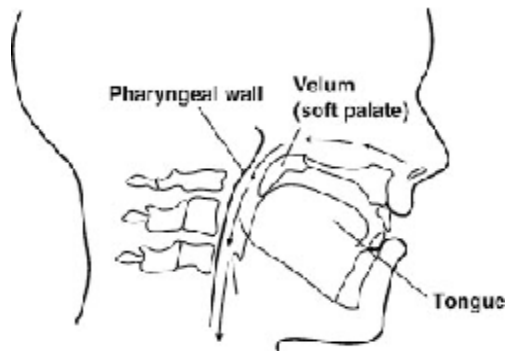


Figure 1.velopharyngeal valve. After Satoh et al., 2005



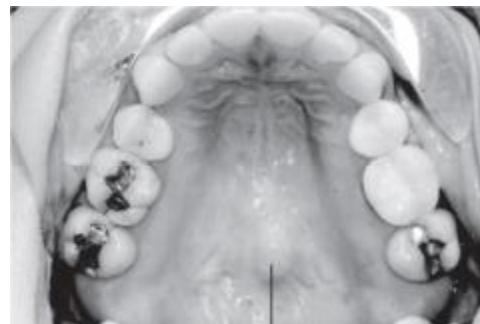

figure 2.palatine torus .After Garcia et al.,2010