

Figure 1: 32 years old male patient with AGA stage IV treated with microneedling with dutsteride. **A**-Clinical photo at baseline, **B**- Clinical photo after 6 month of treatment showing significant hair regrowth, **C**-Trichoscopic image (x50 folds) showing hair diameter heterogeneity and peripilar sign at the baseline, **D**-Trichoscopic image (x50 folds) after 6 months of treatment showing increased hair density per cm².

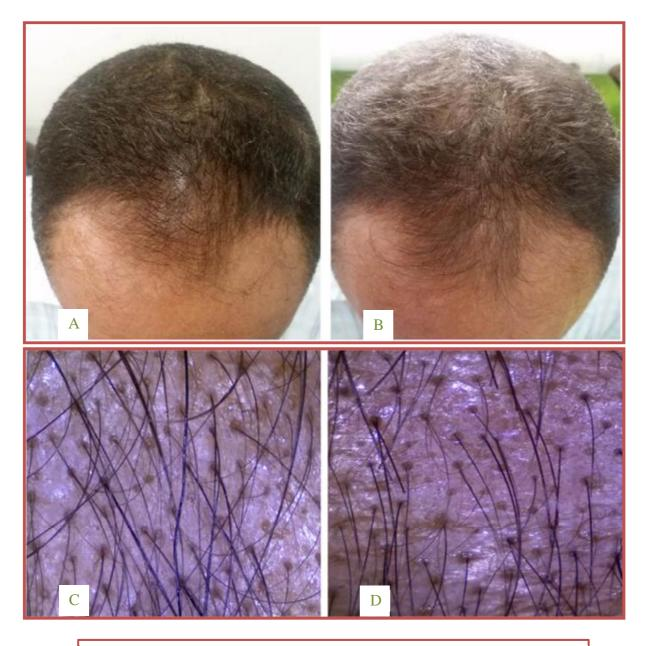

Figure 2: 29 years old male patient with AGA stage III treated with microneedling alone. **A-** Clinical photo at baseline, **B-** Clinical photo after 6 month of treatment showing no significant difference between all hair parameter before and after treatment, **C-**Trichoscopic image (x50 folds) showing hair diameter heterogeneity, significant number of thin hair with single follicular unit at the baseline, **D-** Trichoscopic image (x50 folds) after 6 months of treatment showing no significant difference between all hair parameter before and after treatment showing no significant difference between all hair parameter before and after treatment.