

:

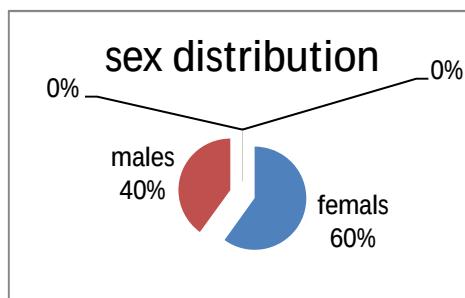

Fig. (1): sex distribution

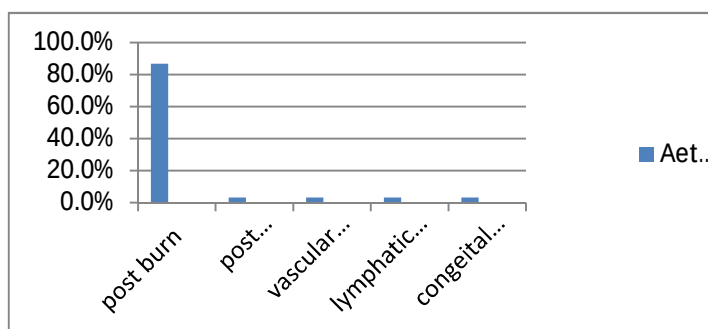

Fig.(2): etiology of lesions.

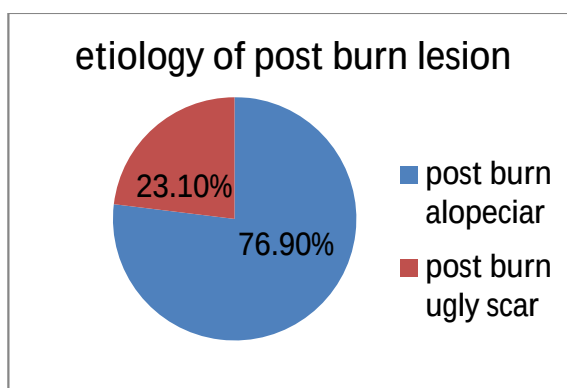

Fig.(3): etiology of post burn lesion

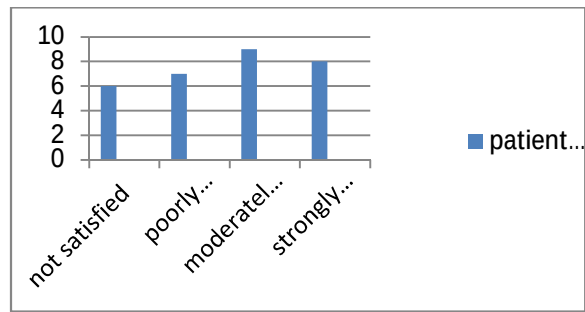

Fig.(4): Patient satisfaction

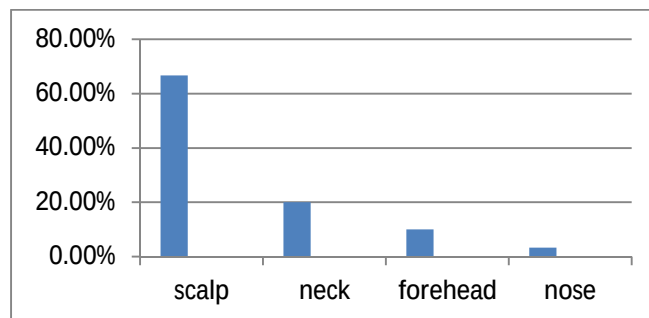

Fig.(5): site of expander's insertion:

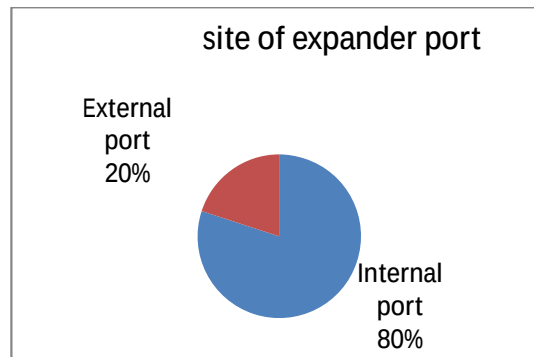

Fig.(6): site of expander ports

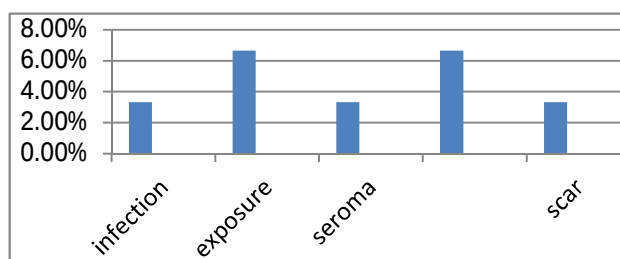

Fig.(7): expander complications

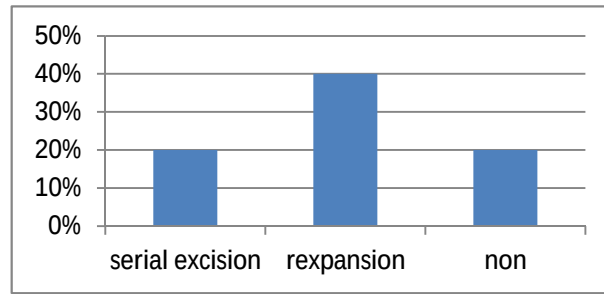

Fig.(8): management of complication.



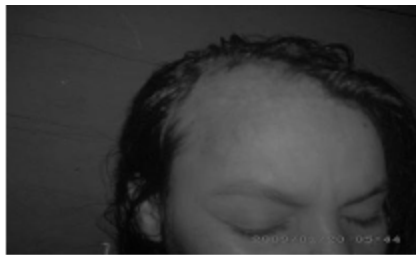

(a)

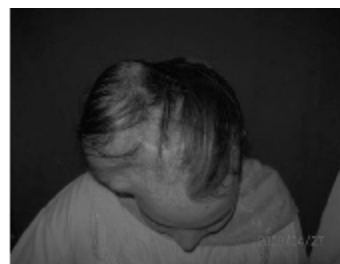

(b)

Fig.(9):a&b pre and postoperative



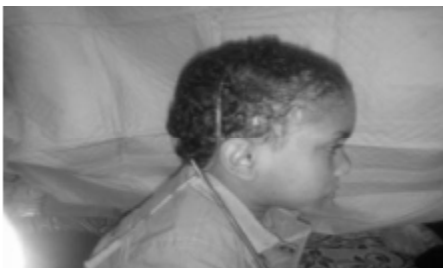

(a)



(b)

Fig.(10): a&b pre and postoperative



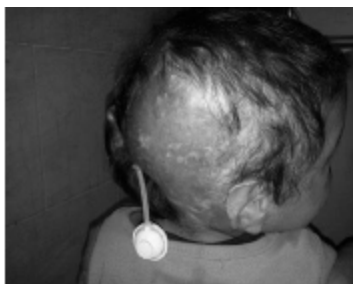

(a)



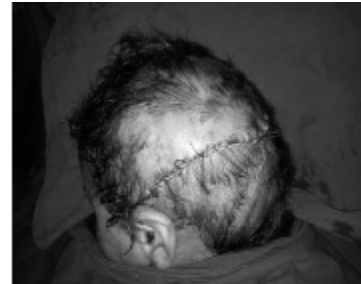

(b)

Fig.(11): a&b pre and postoperative