



Fig. 1- Fissurectomy with stay suture for later flap



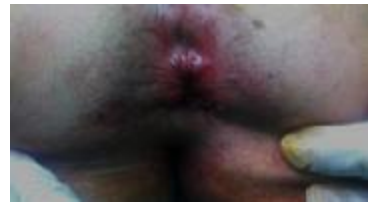

Fig. 2- Anoplasty for posterior CAF



Fig. 3- Healed posterior CAF after fissurectomy with anoplasty