

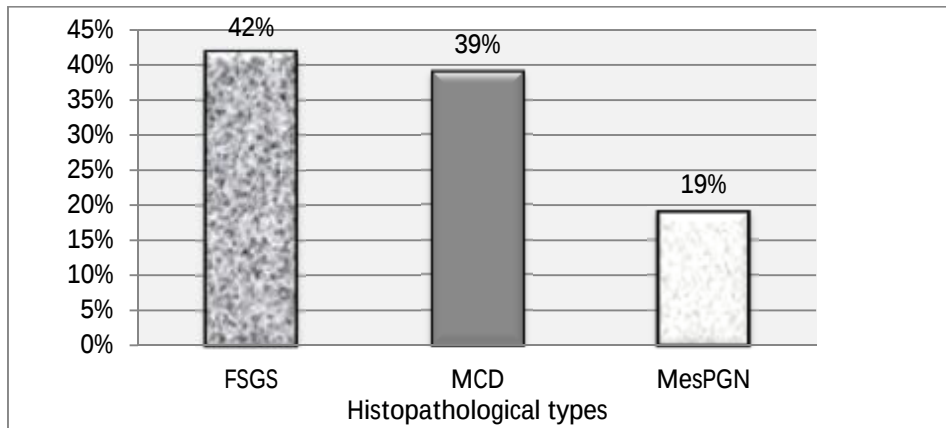


Figure (1): Histopathological spectrum of biopsied patients (FSGS, focal segmental glomerulosclerosis; MCD, minimal change disease; MesPGN, mesangioproliferative glomerulonephritis)