

## Case Examples:



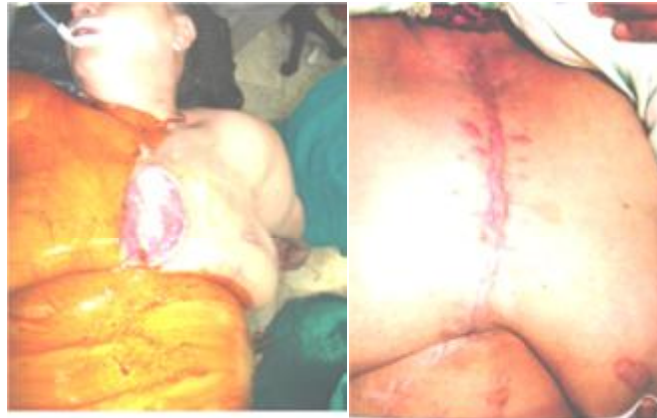

1a) Intraoperative

1b) Postoperative

### Case 1 Pectoralis major myocutaneous flap



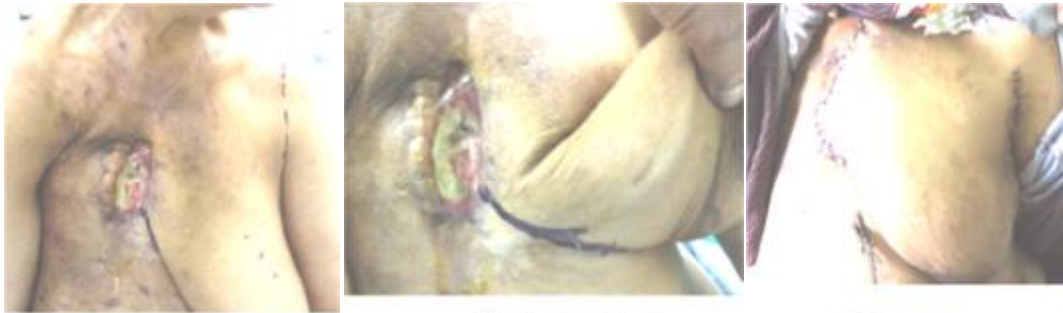

2a) Preoperative and design

2b) Preoperative and design

2c) Postoperative

### Case 2 Pectoralis major myocutaneous flap



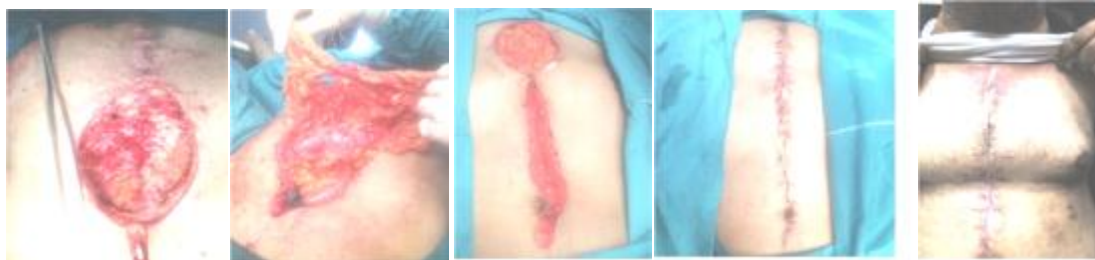

3a) Preoperative

3b) Intraoperative

3c) Intraoperative

3d) Postoperative

3e) Late postoperative

### Case 3 Omental flap



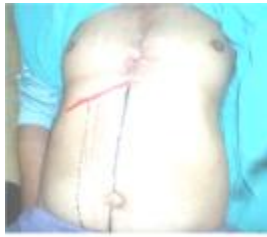

2a) Preoperative and design



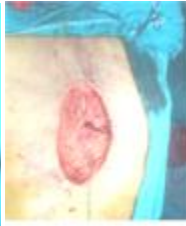

4b) Debridement



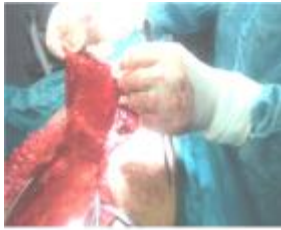

4c) Intraoperative



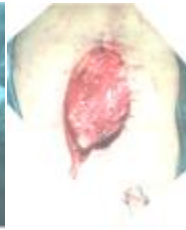

4d) Intraoperative



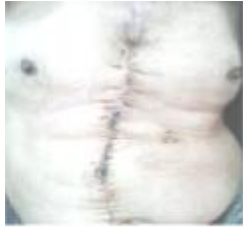

4e) Late postoperative

### Case 4 Rectus abdominis muscle flap



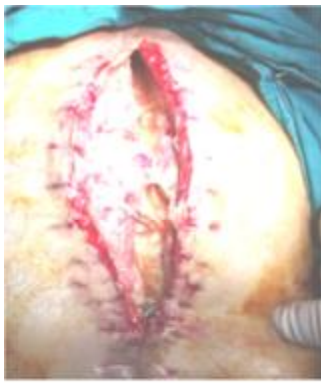

5a) Intraoperative



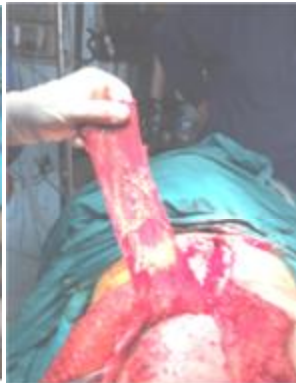

5b) Intraoperative



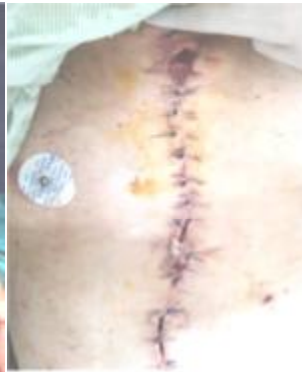

5c) Postoperative

### Case 5 Rectus abdominis muscle flap