Legend of Figures:

Figure 1: Pre-operative left retrograde pyelogram showing the anatomy of the pelvis and The ureter.

Figure 2: Intraoperative picture showing dense adhesions around the PUJ

Figure 3: Follow-up IVU of one of the patients after redo LP after 6 months showing Patent PUJ with improved renal function

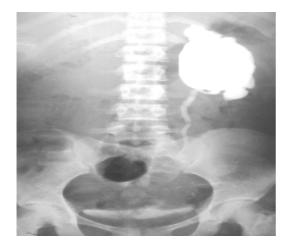

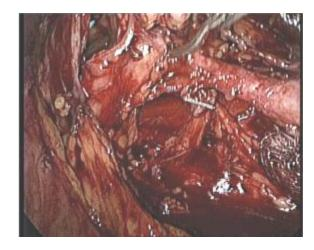

Figure 1 Figure 2

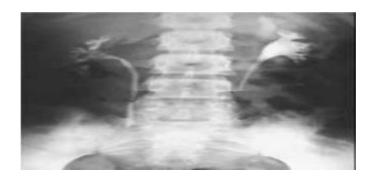

Figure 3