

satisfactory (**Fig 1**).



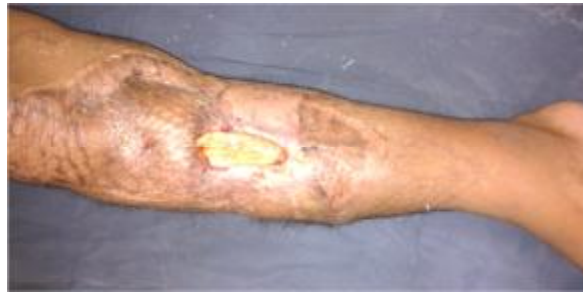

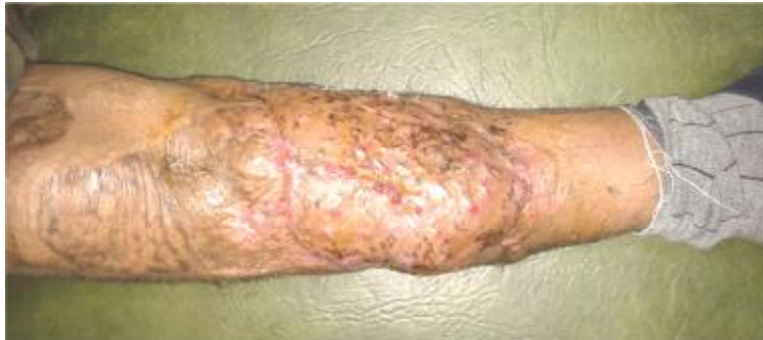

Figure (1): pre and post-operative picture of case 1.

Case (2):



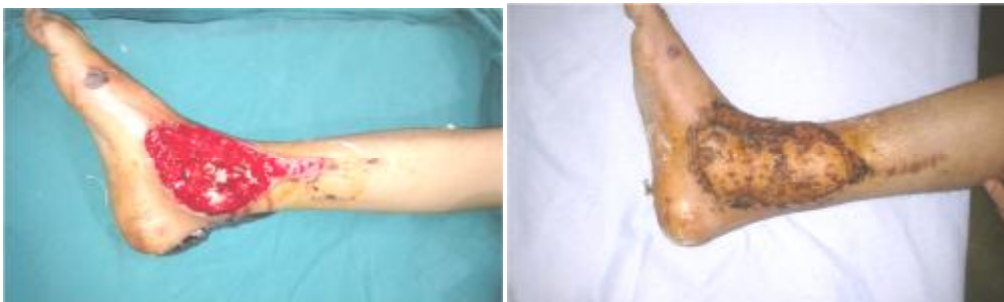

Figure (2): pre and post-operative picture of case 2.