



Figure(1) Ultrasound machine (Toshiba Aplio500)

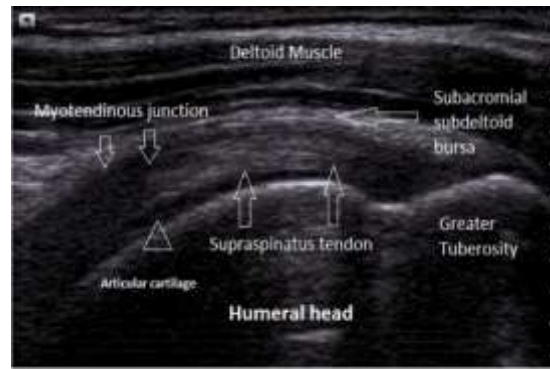

Figure (2). supraspinatus tendon, normal anatomy, longitudinal view[12].

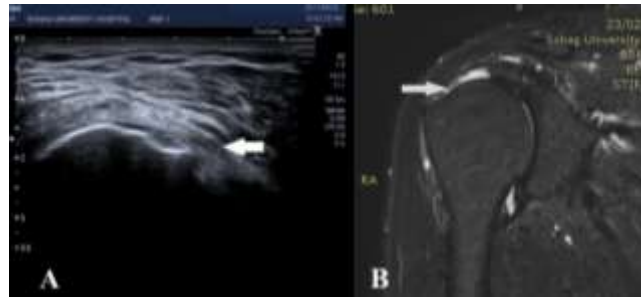

Figure (3 A&B):

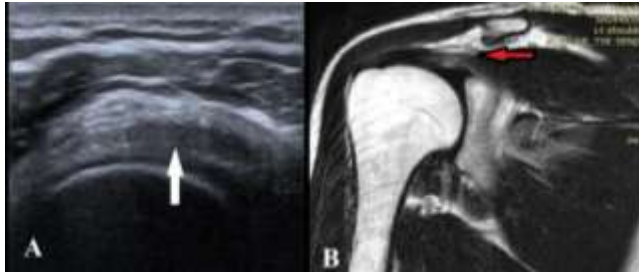

Figure (4 A&B):

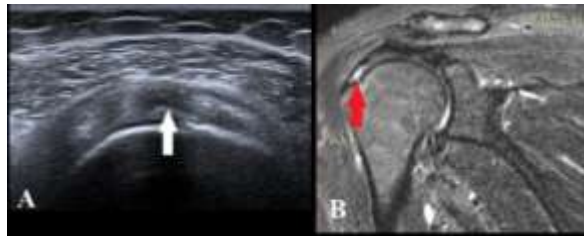

Figure (5 A&B):

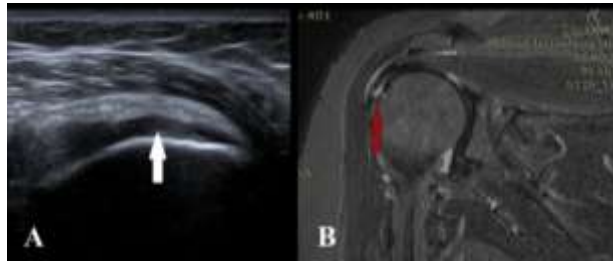

Figure (6 A&B):

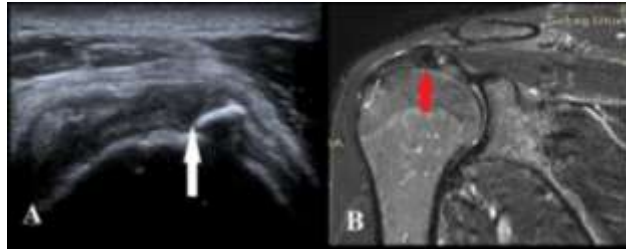

Figure (7 A&B):