

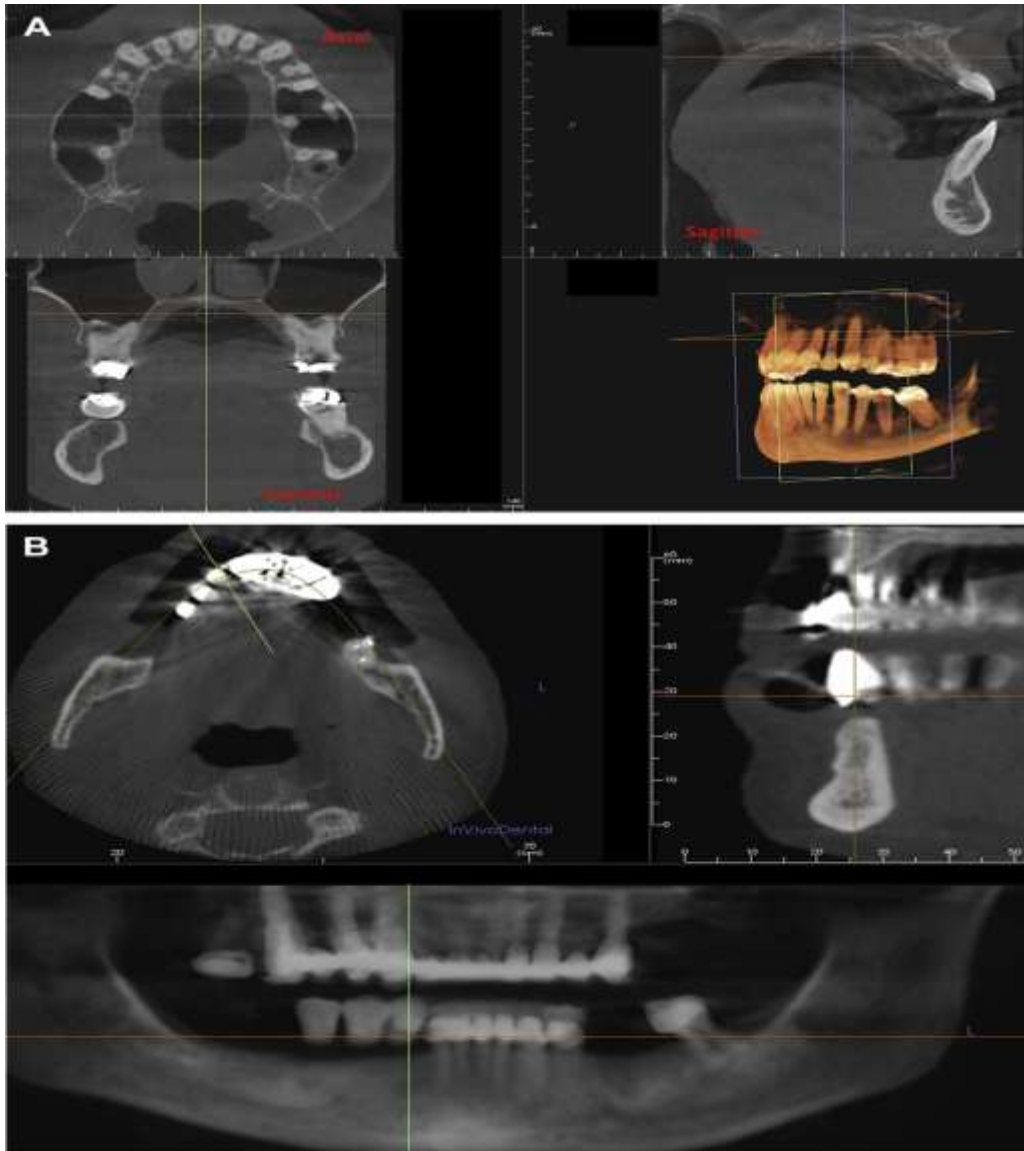


Fig. 1: Multiplanar imaging [7].



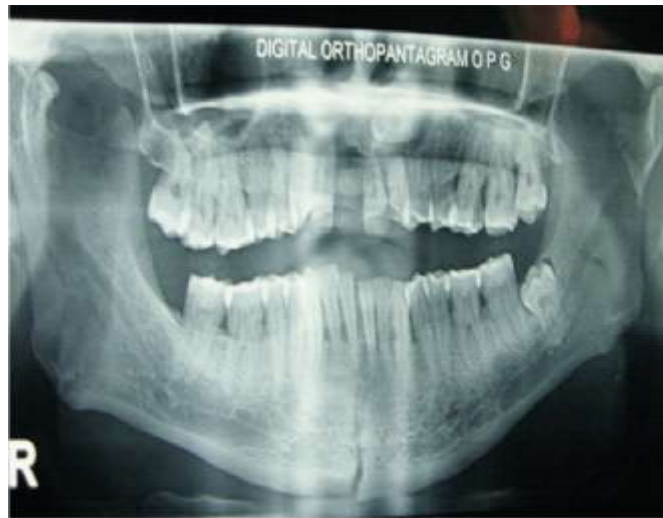

Fig. 2: OPG having a fracture of the symphysis and bilateral condylar fracture of the mandible [16].



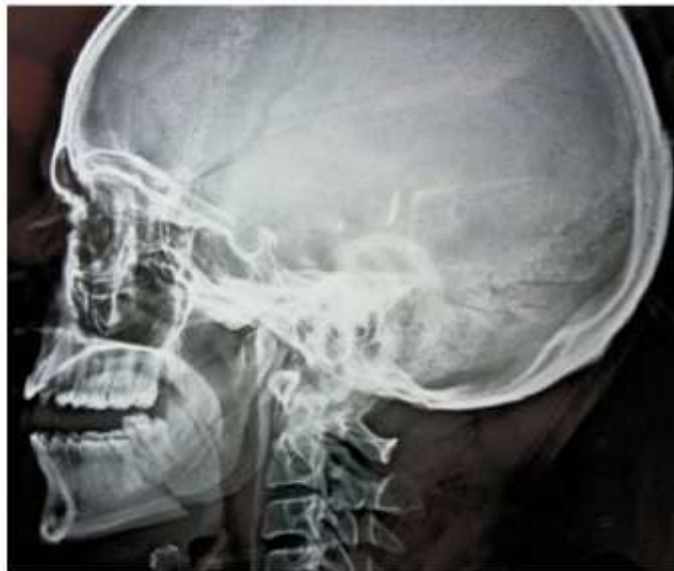

Fig. 3: Lateral view of the face showing a fracture of the body of the mandible [16].



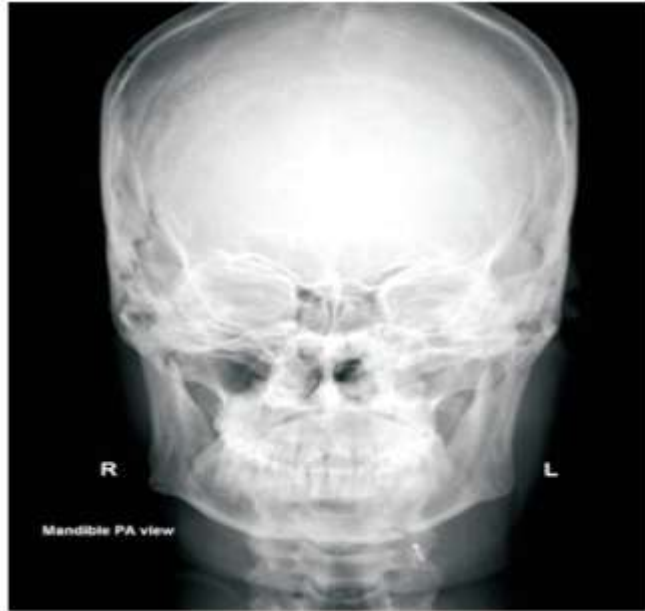

Fig. 4: PA views of mandible showing a fracture of Lt. body of the mandible [16].

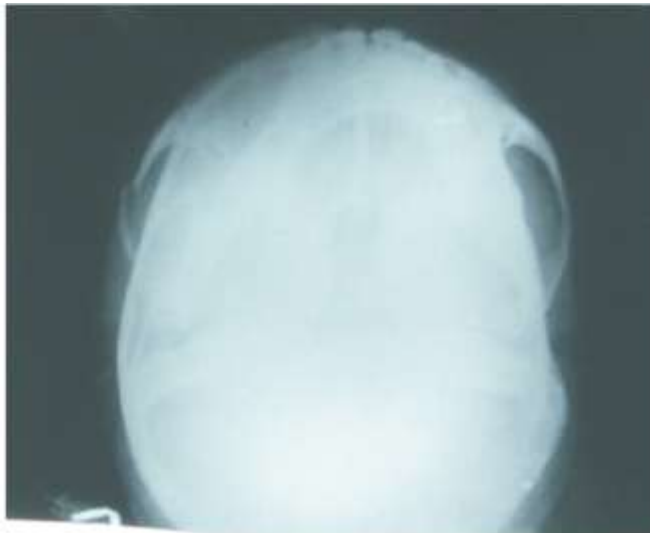

Fig. 5: Submento-vertical view showing a fracture of Lt. zygomatic arch [16].



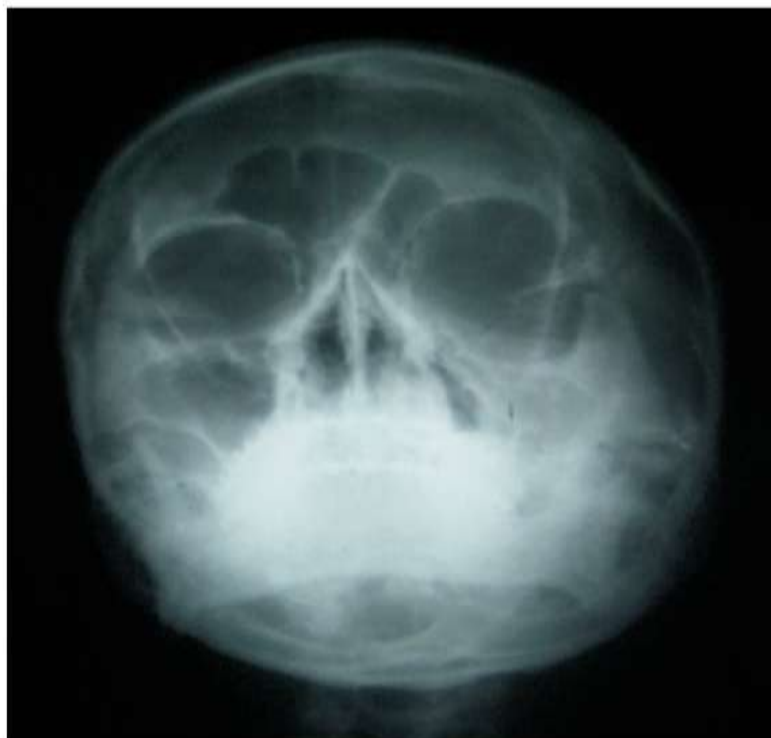

Fig. 6

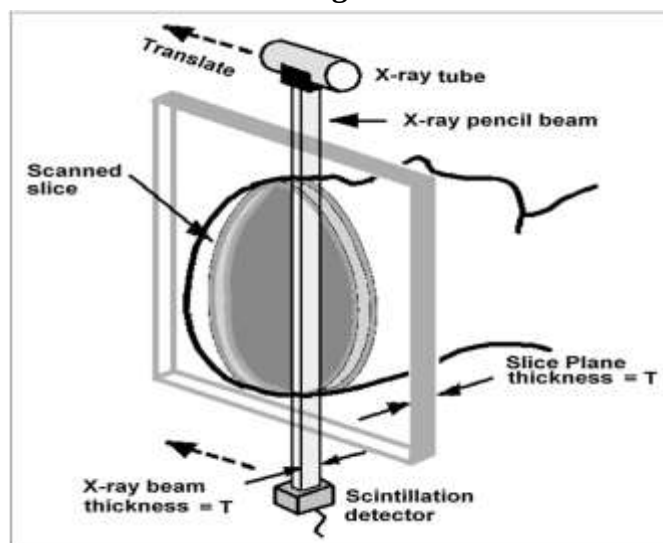

Fig. 7

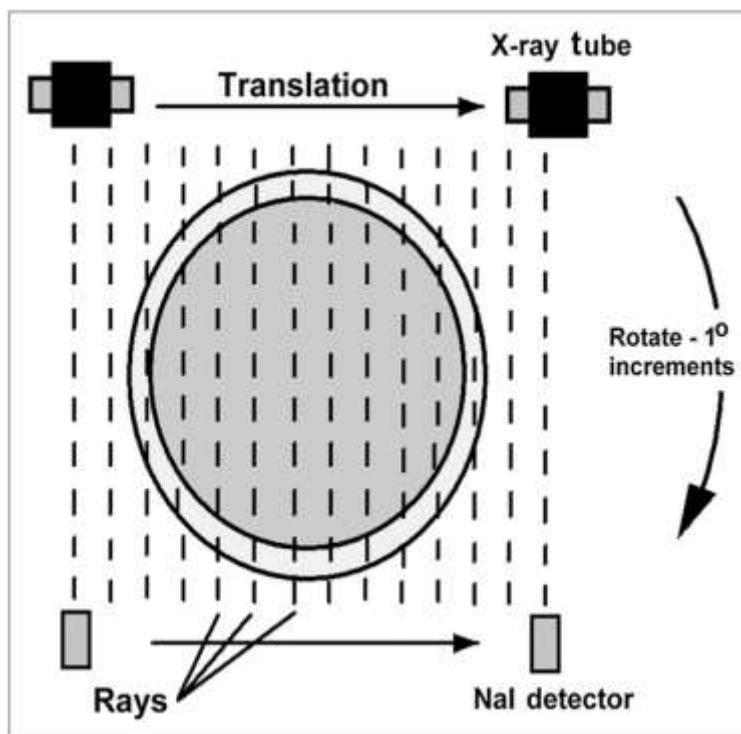

Fig. 8

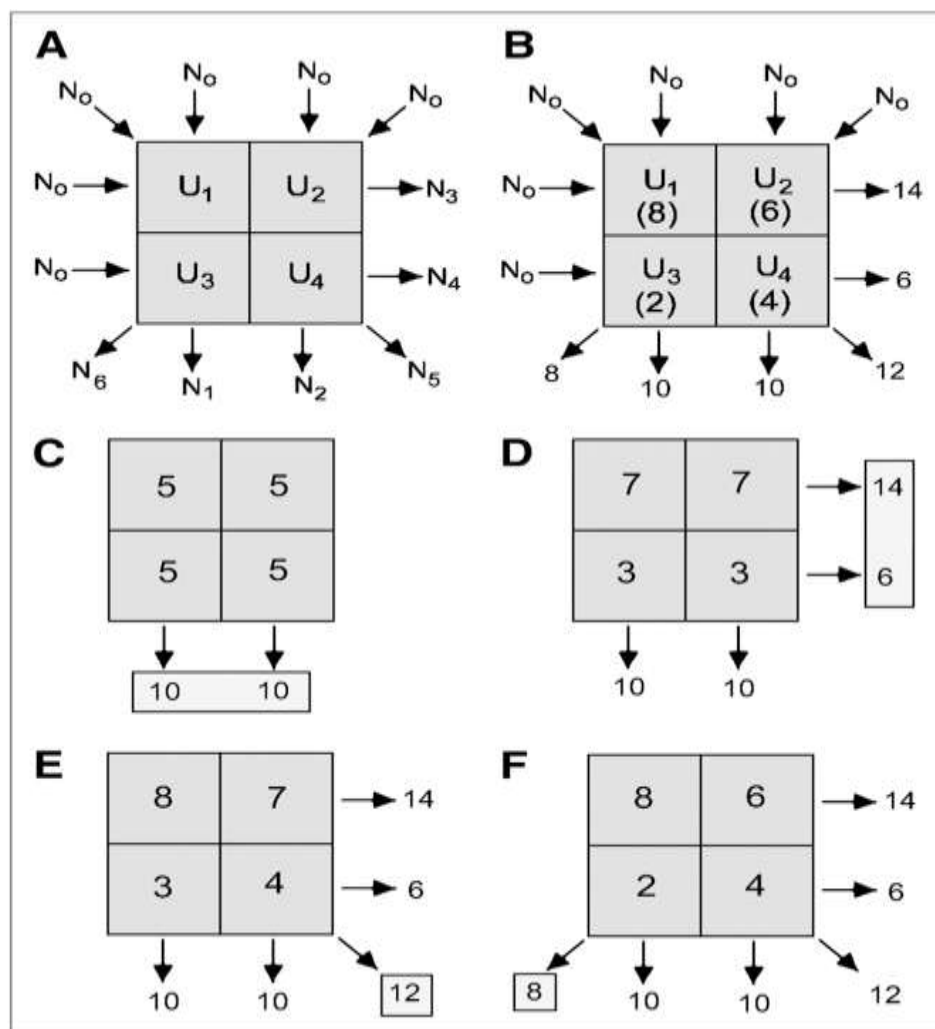

Fig. 9

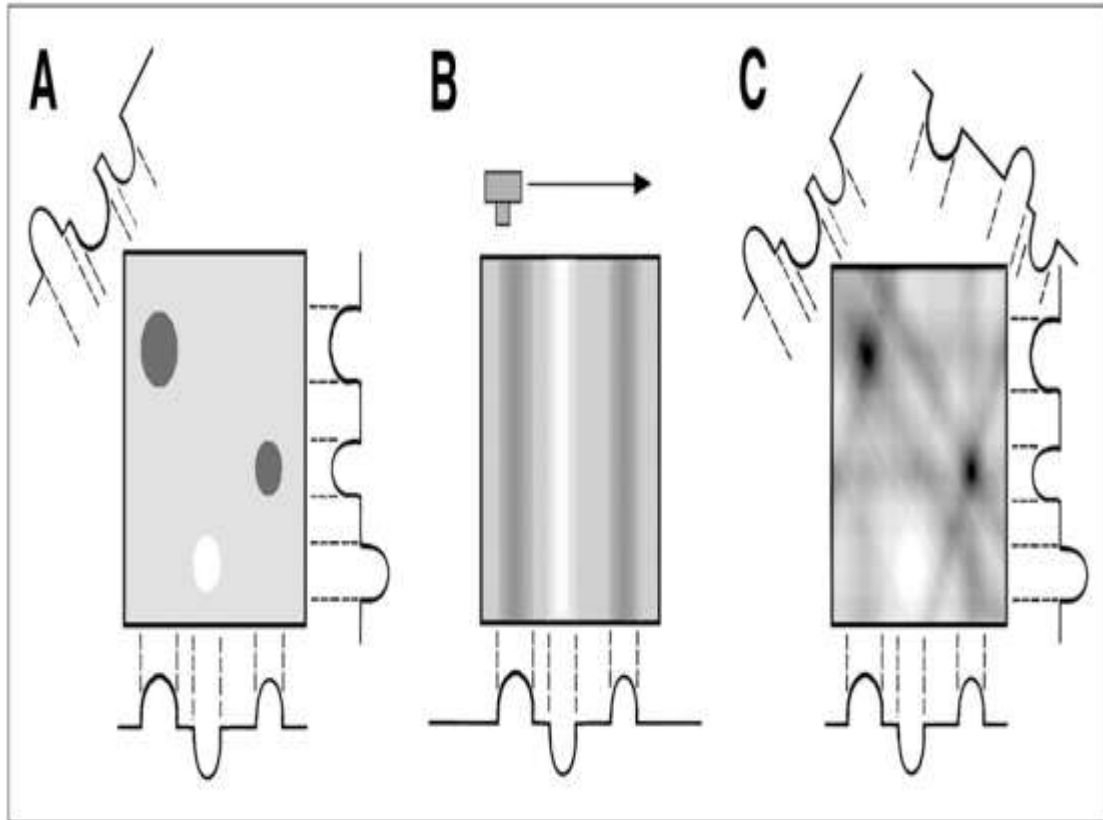

Fig. 10

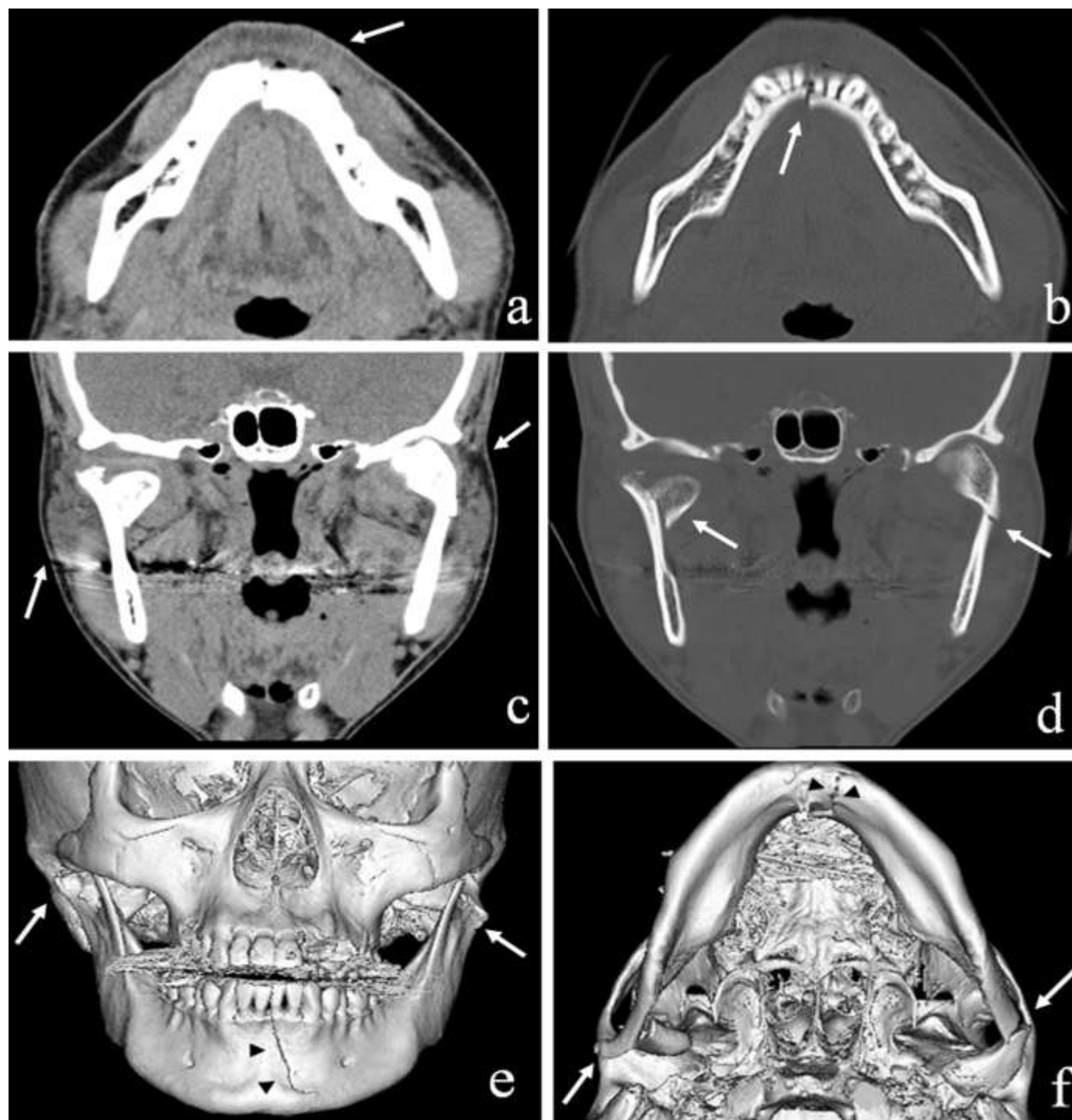

Fig. 11

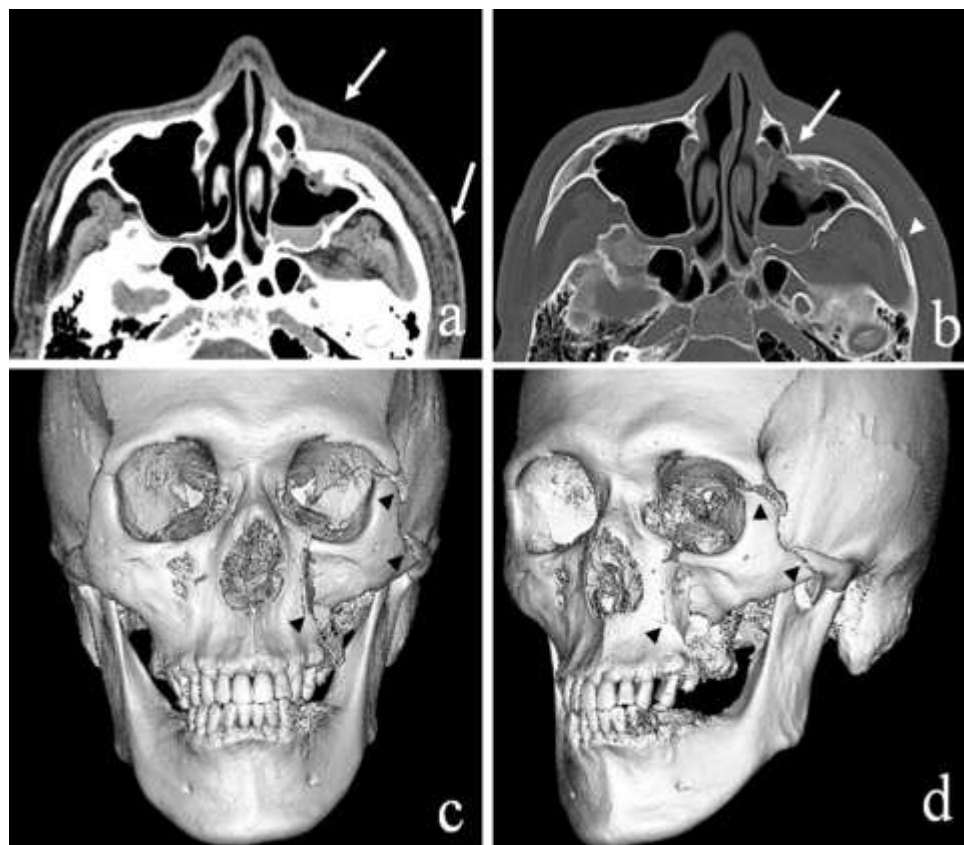

Fig. 12