



**Figure (1):** Patient No.1: Female 21 years old Preoperative photos: Lt. DRS type I, grade 4 over shooting in adduction,grade 3 globe retraction



**Figure (2):** Patient No. 2: Female 15 years old Preoperative photos: Lt. DRS type II, exotropia 15 prism diopter, Rt. Face turn, grade 2 globe retraction



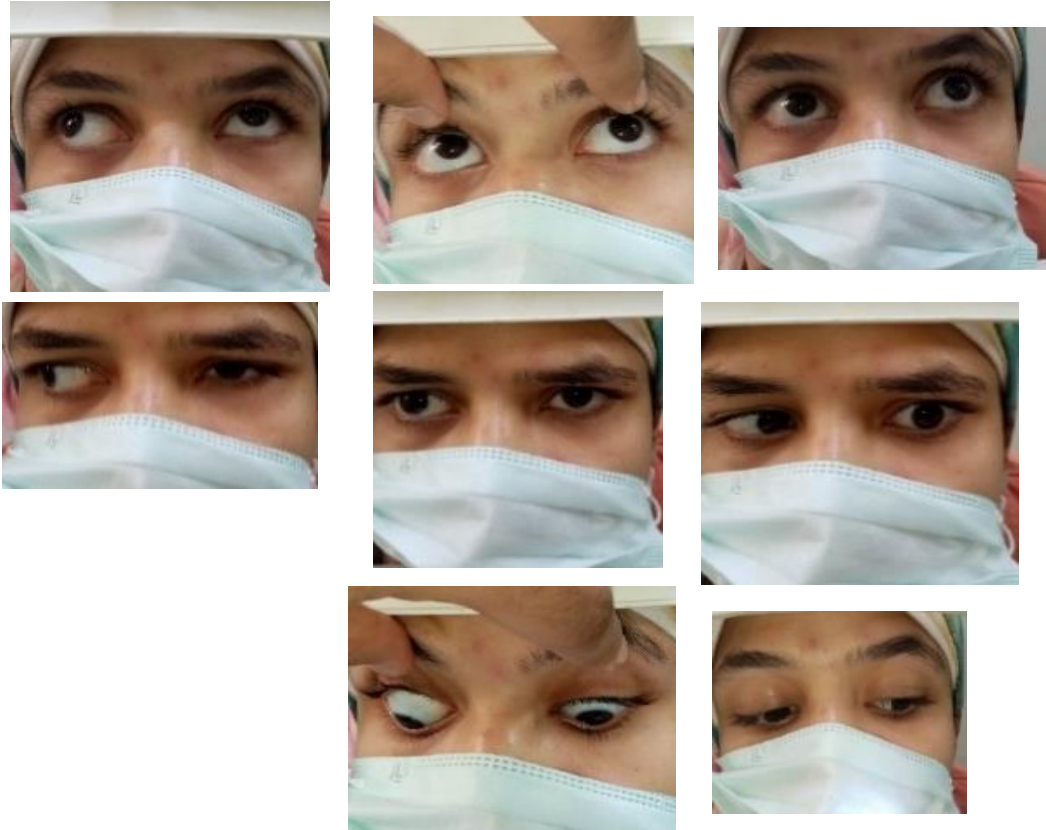

**Figure (3):** Patient No. 3: Female 16 years old Preoperative photos: Lt. DRS type III, grade 1 over shooting in adduction, grade 2 globe retraction



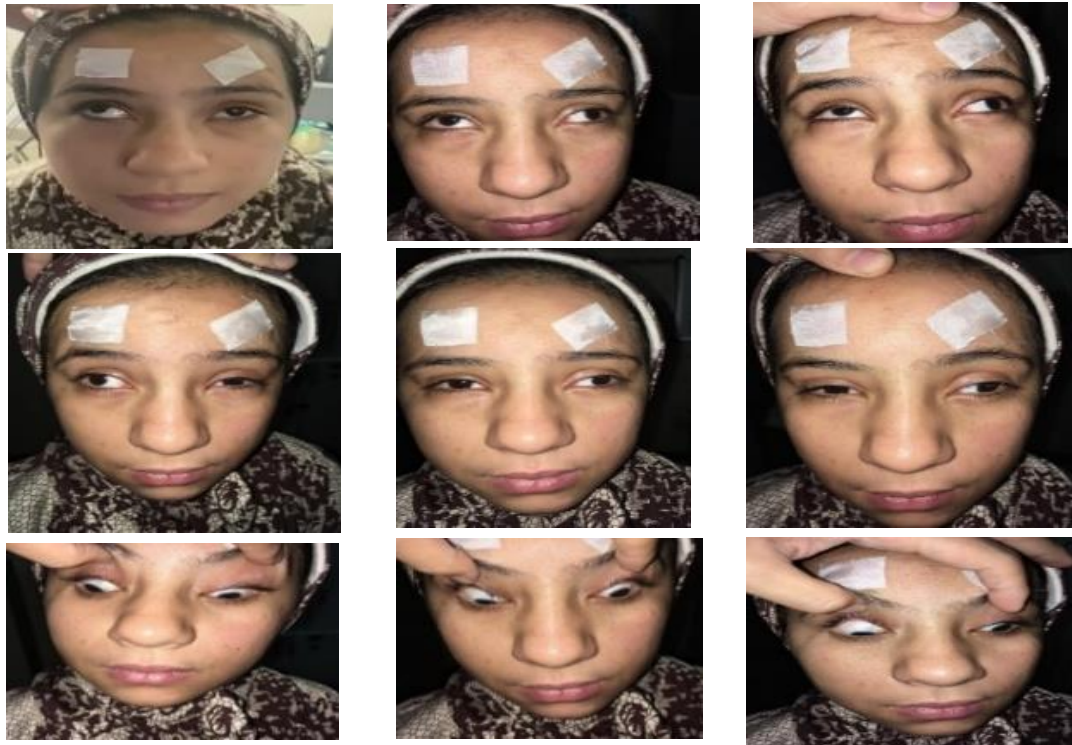

**Figure (4):** Patient No. 4: Female 20 years old Preoperative photos: Bilateral DRS type III, Lt. exotropia 35 prism diopter in 1ry position, V pattern exotropia, grade 3 globe retraction